

⚙️ Configuration

⊖ Model Selection?

VGG16 (98.18% Accuracy)

▼

🎯 Confidence Threshold?

0.50

📷 Imaging Modality?

X-ray

▼

👤 Patient Information

Kabir

Age

23

−

+

Gender

Male

▼

Symptoms

e.g., cough, fever, chest pain

📊 Model Status

✓ VGG16 model loaded

✓ CNN model loaded



Medical Imaging Assistant

AI-Powered Diagnostic Support for Radiological Analysis

X-ray • MRI • CT Scan Analysis

  Detects 2 Classes: Normal vs Pneumonia

  Upload Medical Image?

Drag and drop or browse to upload

  Pneumonia2.jpg 12.7KB

+

 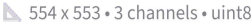 554 x 553 • 3 channels • uint8



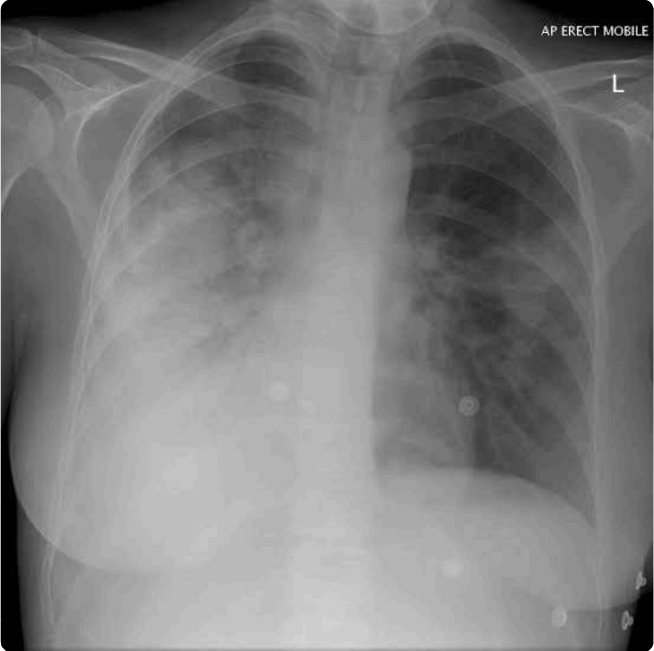

Uploaded Image

  Quick Actions

Analyze Image

✓ Analysis complete!

Reset

  Analysis Results

Report

Visualizations

Explainability

Comparison

History

  Explainability

Understanding why the AI made this decision

  Quick Summary

⚠️ Pneumonia detected with 100.0% confidence. Please consult a radiologist for confirmation.

  Key Factors

localhost:8501

1/2

- **Primary Diagnosis:** Pneumonia (100.0% confidence)
- **Top 3 Differential Diagnoses:** 1. Pneumonia (100.0%) 2. Normal (0.0%)
- **Clinical Features Identified:**
 - Lung opacity in affected regions
 - Airspace consolidation patterns
 - Possible pleural effusion

📄 **Model Information**

Accuracy	Sensitivity	Specificity
98.18%	97.89%	98.47%
Parameters	Training Time	Dataset Size
~14.7 million	~1 hour	~10,000 imag...

Architecture: VGG16 base (16 layers) + Custom classification head

Strengths: High accuracy, excellent generalization, robust

Weaknesses: Larger model size, slightly slower inference